# PATHOLOGICAL EFFECT OF LOW GRADE AFLATOXICITY IN BROILERS

# RATHOD PRAVIN RAMDAS<sup>1\*</sup>, KULKARNI GANGADHAR BALKRISHNA<sup>2</sup> AND GANGANE GOVIND<sup>2</sup>

<sup>1</sup>Department of Veterinary Pathology, College of Veterinary and Animal Sciences, Udgir, Latur - 413 517 (M.S) <sup>2</sup>Department of Veterinary Pathology, College of Veterinary and Animal Sciences, Parbhani - 413 402 (M.S) e-mail: pravintoo@gmail.com

**KEYWORDS** 

Pathology Aflatoxin Broiler

**Received on :** 21.05.2013

Accepted on : 22.08.2013

\*Corresponding author

## **INTRODUCTION**

Aflatoxins are produced by the strains of Aspergillus flavus and Aspergillus parasiticus and can be present as contaminants in a variety of food and feedstuffs (Beg et al., 2006; Richard, 2007; Shah et al., 2010 and Starling et al., 2012). The mechanisms of action of aflatoxins involve their metabolism to reactive intermediates, which bind to macromolecules with consequent disruption of transcriptional and translational processes (DIAZ, 2005). Aflatoxin B1 is the most prevalent form and has potent hepatotoxic, carcinogenic, genotoxic, immunotoxic and other adverse effects in many animal species including poultry (Miller and Wilson, 1994; Richard, 2007; Fink-Gremmels, 2008; Rawal et al., 2010). Since definitive ways for complete detoxification of mycotoxin contaminated food and feed do not exist, new approaches to mitigate mycotoxicosis are being investigated (Bintvihok and Kositcharoenkul, 2006; Madrigal-Santillan et al., 2007; Ozen et al., 2009; Sirajudeen et al., 2011). Aflatoxin B1 can occur as natural contaminant with poultry feed. Since aflatoxin B1 has been shown to exert an inhibitory effect on hepatic cytochrome P450 monooxygenases (Guerre et al., 1996a, b, 1999, 2000; Meissonnier et al., 2007). It has been suggested that a different doses of aflatoxins at low concentration may have negative effects. The above facts and the limited literature on this subject prompted the authors to study the pathological changes in various organs of broiler chickens fed with low grade aflatoxin.

# MATERIALS AND METHODS

## ABSTRACT

Experimental mycotoxicoses was induced into broiler chickens by feeding 100 and 150 ppb aflatoxin from 0 to 45 days of age to evaluate the gross and histopathological changes. Grossly, the liver was enlarged, icteric, mottled soft and friable. Histopathologically, the liver showed hepatomegaly, focal necrosis, degenerative changes of hepatic cell, icteric mucous membranes, petechial haemorrhages, diffuse centrilobular necrosis, fatty change, chronic toxicity resulted in cirrhosis and bile duct hyperlpasia. Renal parenchyma showed degeneration and necrosis of tubules with focal lymphocytic infiltration in kidneys. In lungs shows congestion and oedema. Brain was showed occasional congestion & vacuolation. Spleen was congested and slightly increased in size. Bursa of fabricius was showed slight congestion throughout the study. Thus from above observations it was concluded that aflatoxin fed at 100 and 150 ppb have adverse effect on general health of broilers.

## Broilers and diet

Ninety one-day-old, Vencobb 400 broiler chicks were obtained from a commercial hatchery. Individually weighed chicks were divided at random into three groups. The chicks were housed in electrically heated compartments with continuous lighting and were fed a commercial feed starter (maize and soybean based, 230 g protein, 13.80 MJ ME kg Â1) up to 21 days and thereafter a grower diet (215 g protein, 13.60 MJ ME kg Â1) up to 45 days. Broiler chickens were allowed access to the diets and water *ad libitum*. The basal diets were tested for possible residual aflatoxin before feeding and there were no detectable levels present.

#### **Experimental design**

The experimental design consisted of three dietary treatments: (1) Control: Basal diet; (2) Treatment Basal diet + 100 ppb aflatoxin in diet; (3) Treatment Basal diet + 150 ppb aflatoxin in diet. All the results were analysed statistically by analysis of variance to determine the means and standard error, as per the method described by (Snedecor and Cochran, 1967).

# Aflatoxin

The Aflatoxin was produced from *A. parasiticus* NRRL 2999 culture (USDA, Agricultural Research Service, Peoria, IL) via fermentation of rice by the method of Shotwell *et al.* (1966). Successfully fermented rice was then steamed to kill the fungus, dried and ground to a fine powder. The aflatoxin content in rice powder was analyzed by the method of Shotwell *et al.* (1966) and measured by sending feed sample to Nammakkal.

#### Pathological examination

When the chicks reached 15<sup>th</sup>, 30<sup>th</sup> & 45<sup>th</sup> days of age, the feeding trial was terminated and 10 broilers from each treatment were selected at random and sacrificed for pathological examination. Selected animals were weighed before being sacrificed. A detailed necropsy was then conducted. The liver, kidney, lung, brain, spleen and bursa of fabricius were removed. Tissue samples from these organs were collected in 10% neutral buffered formalin. After fixation, samples were dehydrated in alcohol, cleared in xylene and embedded in paraffin wax. Sections were cut at 5 im and stained with haematoxylin and eosin (Culling, 1974). Microscopically, hepatocellular degeneration in livers showed changes as follows; Slight mild hepatocellular swelling due to hydropic degeneration and fatty changes only in centrilobular areas. Moderate clear hepatocellular swelling in both centrilobular and midzonal areas. Severe diffuse and severe hepatocellular swelling, cytoplasm paleness and rupture.

## RESULTS

Grossly, the livers from the 100 & 150 aflatoxin groups fed birds showed mild to moderate enlargement, pallor, occasional mottling and gall bladder distension respectively. Kidneys were enlarged, pale or congested with a few petechiae. Microscopically, the livers of the 100 & 150 aflatoxin groups fed birds revealed vacuolar degeneration, fatty degeneration (Fig. 3 b), lymphoid aggregation (Fig. 2) and degeneration of the hepatocytes. The hepatocytes showing fatty changes coalesced to form fatty cysts. The architecture of the liver was completely altered and the regenerating hepatocytes were arranged in acinar patterns (Fig. 3 a). The acinar hepatocytes also showed fatty degeneration and fatty cysts in some areas. Congestion, bile duct hyperplasia, focal infiltration of heterophils and mononuclear cells, perivascular infiltration of mononuclear cells and heterophils and fibrosis were also noticed in the livers. Kidneys revealed congestion, focal haemorrhages, increased glomerular cellularity (Fig. 1 a) and vacuolar degeneration of tubular epithelium (Fig. 1 b) in all toxin fed groups. In addition, occasional thickening of basement membrane in the 150 ppb group aflatoxin fed birds. Granular degeneration of sarcoplasm, necrosis and collection of mononuclear cells in the heart and hyaline degeneration, necrosis and mononuclear cell infiltration of the pectoral muscle were also observed. The spleens showed lymphoid depletion, an increase in the number of germinal centres and reticulum cell hyperplasia in all toxin treated birds. The bursa of the Fabricius of the 100 & 150 ppb aflatoxin groups fed revealed a lack of cortico-medullary differentiation, generalized lymphoid depletion and heterophilic infiltration. Mild to marked congestion in lungs was seen from birds. There was minimal vacuolation and congestion in the brain of birds aflatoxin fed at 150 ppb. The histopathological organs of birds belonging to control group did not show any change throughout the study period.

#### DISCUSSIONS

The gross and microscopic investigations in the previous

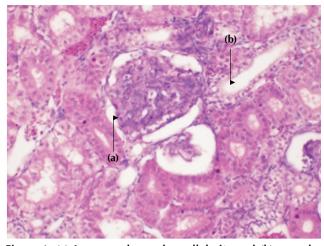

Figure 1: (a) Increase glomerular cellularity and (b) vacuolar degeneration in tubules of kidney of aflatoxicated group (X400 H and E)

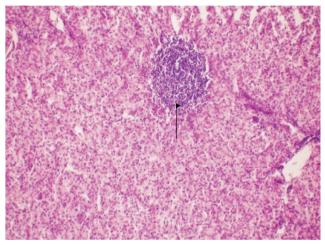

Figure 2: Liver section showing focal lymphoid aggregation with degenerative changes in aflatoxicated group (X100 H and F)

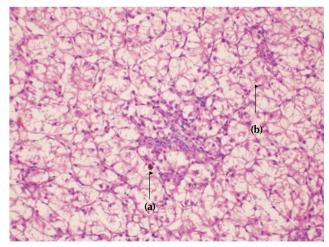

Figure 3: Liver section showing acinar pattern with mononuclear cell infiltration and (b) fatty degeneration in hepatic parenchyma in aflatoxcate group (X200 H and E)

studies showed that aflatoxin affected the organs belonging to the haemopoietic, immune and reticulo- endothelial systems (Ortatatli and Oguz, 2001, Kumar and Chidambaram, 2009; Khan et al., 2010; Agha et al., 2011 and Starling et al., 2012). In this study, the detrimental effects of aflatoxin were investigated in the point of pathological changes. Liver, kidney and the immune system organs are considered to be target organs for aflatoxin and these are primarily affected in aflatoxicosis groups. The particular aim of this study was to induce chronic aflatoxicosis in broilers during one broiler production period (45 days) with lower aflatoxin levels (100 and 150 ppb), which may naturally occur under field conditions. Many studies have been performed to observe the toxic effects of aflatoxin on the target organs with higher levels of aflatoxin (1-5 ppm). It is also important to determine the minimal aflatoxin levels that affect broilers in terms of histopathology. In this study, the toxic effects of aflatoxin on liver, kidney and bursa of Fabricius have been clearly observed by feeding 100 and 150 ppb aflatoxin fed for 45 days. However, it cannot be concluded from the present investigation that whether 100 ppb aflatoxin level causes aflatoxicosis in broilers as no significant difference was observed compared to the control group. This critical aflatoxin level (150 ppb) has been supported by other studies that reported the clinical, haematological, biochemical and histopathological changes began at 150 ppb onwards in feed in broilers (Giambrone et al., 1985; Marguez and Hernandez, 1995; Khajarern and Khajarern, 1999, Ortatatli et al., 2005 & Sawarkar et al., 2011). The published report on performance of the same broilers used in this study showed that 150 ppb aflatoxin in feed significantly reduced the performance of chicks (Ghosh et al., 1989; Bakshi et al., 1995; Oguz et al., 2000 & Denli, M., 2009) in agreement with the pathological results in the present study. However, the humoral immunity of these chicks was affected in the lower AF dose (100 ppb) in feed (Oguz et al., 2003, Ortatatli et al., 2005 & Bedre et al., 2010). That no macroscopic changes were found even in target organs in this study could be due to the lower levels of aflatoxin used. However, even if mild, some histopathological changes were seen in liver, kidneys and bursa Fabricius from the chicks receiving the 150 ppb aflatoxin alone diet. The moderate histopathological changes observed in this study are in agreement with the results of previous studies performed by various lower levels of aflatoxin (100 – 500 ppb) in broilers (Giambrone et al., 1985; Balachandran, C. and R. Ramkrishnan 1987, Ghosh et al., 1989; Marquez and Hernandez, 1995 and Bedre et al., 2010), laying hens (Dafalla et al., 1987), ducks (Sell et al., 1998; Khajarern and Khajarern, 1999), wild turkeys (Quist et al., 2000). Previous studies have stated that the periportal fibrosis and bile-duct hyperplasia findings, in particular, may constitute chronic aflatoxicosis cases and indicate the regenerative changes in the liver. (Espada et al., 1992, Raja Kumar and Chidambaram Balachandran 2009, and Bedre et al., 2010) have also reported that vacuolation of liver cells and cellular depletion in the follicle medulla of the bursa Fabricius appeared first and persisted during the recovery phase in experimental aflatoxicosis. These findings support our results, indicating that chronic aflatoxicosis can be produced by feeding lower levels of aflatoxin (100 and 150 ppb) over a long-term period (45 day). These results clearly demonstrated that slight to moderate histopathological lesions were observed in broilers fed a diet containing 100 & 150 ppb aflatoxin toxicity respectively.

#### ACKNOWLEDGEMENTS

The authors thank Head of Department, Department of Veterinary Pathology, for providing necessary facilities. First author also thanks Associate Dean, COVAS, Parbhani for giving opportunity for conduct of thesis work of his post graduate programme.

#### REFERENCES

Agha W. Yunus., E. Razzazi-Fazeli, Josef Bohm 2011. Aflatoxin B1 in Affecting Broiler's Performance, Immunity, and Gastrointestinal Tract: A Review of History and Contemporary Issues. *Toxins*. 2011(3): 566-590.

Bakshi, C. S., Sikdar A. and Chattopadhyay, S. K. 1995. Experimental aflatoxicosis in commercial broilers: Pathomorphological studies. *Indian J. Vet. Pathol.* **19(2):** 112-115.

Balachandran, C. and Ramkrishnan, R. 1987. An experimental study on the pathology of aflatoxicosis in broiler chickens. *Indian Vet. J.* 64(11): 911-914.

Bedre D. K., Kulkarni, G. B., Gangane, G. R., Mote, C. S. and Dhaygude, V. S. 2010. Efficacy of 'Toxiroak'(herbal preparation) on gross and histopathological observations in mycotoxicosis in broilers. *Indian J. Vet. Pathol.* **34(2):** 141-144.

Beg, M. U., Al-Mutairi, M., Beg, K. R., Al-Mazeedi, H. M., Ali, L. N. and Saeed, T., 2006. Mycotoxins in poultry feed in Kuwait. Arch. Environ. Contam. *Toxicol.* 50: 594-602.

**Bintvihok, A., Kositcharoenkul, S. 2006.** Effect of dietary calcium propionate on performance, hepatic enzyme activities and aflatoxin residues in broilers fed a diet containing low levels of aflatoxin B1. *Toxicon.* **47:** 41-46.

**Culling, C. F. A. 1974.** Hand book of histopathological & histochemical techniques, 3<sup>rd</sup> Edn. Butterworth & Co. Ltd. pp. 29-221.

Dafalla, R., Yagi, A. I. and Adam, S. E. I. 1987. Experimental aflatoxicosis in hybro-type chicks; sequential changes in growth and serum constituents and histopathological changes. *Veterinary and Human Toxicology*. 29: 222-225.

Denli, M., Blandon, J. C., Guynot, M. E., Salado, S. and Perez, J. F. 2009. Effects of dietary AflaDetox on performance, serum biochemistry, histopathological changes, and aflatoxin residues in broilers exposed to aflatoxin B1. *Poultry Science*. 88: 1444-1451.

DIAZ, D. E. (2005): The Mycotoxin Blue Book. Nottingham University Press, Nottingham.

**Espada, Y., Domingo, M., Gomez, J. and Calvo, M. A. 1992.** Pathological lesions following an experimental intoxication with aflatoxin B1 in broiler chickens. *Research in Veterinary Science*. **53**: 275-279.

Fink-Gremmels, J. 2008. The role of mycotoxins in the health and performance of dairy cows. *Vet. J.* 176: 84-92.

Ghosh, R. C., Chauhan, H. V. S., Jha, G. J. and Singh, K. K. 1989. Pathology of aflatoxicosis in chickens. *Indian J.Vet.Path.* **13**: 14-18.

Giambrone, J. J., Diener, U. L., Davis, N. D., Panangala, V. S. and Hoerr, F. J 1985. Effects of purified aflatoxin on broiler chickens. *Poult. Sci.*, 64: 852-858.

Guerre, P., Eeckhoutte, C., Larrieu, G., Burgat, V. and Galtier, P. 1996a. Dose-related effect of aflatoxin B1 on liver drug metabolizing enzymes in rabbit. *Toxicology*. **108**: 39-48.

**Guerre, P., Larrieu, G., Burgat, V. and Galtier, P. 1999.** Cytochrome P450 decreases are correlated to increased microsomal oxidative damage in rabbit liver and primary cultures of rabbit hepatocytes exposed to AFB1. *Toxicol. Lett.* **104:** 117-125.

Guerre, P., Larroque, C., Pineau, T., Burgat, V. and Galtier, P. 1996b. Reduced cytochrome P450 and increased heme oxygenase in liver during rabbit aflatoxicosis. *Life Sci.* 58: 1883-1889.

**Guerre, P., Pineau, T., Costet, P., Burgat, V. and Galtier, P. 2000.** Effects of AFB1 on CYP 1A1, 1A2 and 3A6 mRNA, and P450 expression in primary culture of rabbit hepatocytes. *Toxicol. Lett.* **111:** 243-251.

Khajarern, J., and Khajarern, S., 1999. Positive effects of Mycosorb against aflatoxicosis in ducklings and broilers. In: Poster presentation at Alltech s 15<sup>th</sup> Annual Symposium on Biotechnology in the Feed Industry, Lexington, KY.

Khan W. A., Khan, M. Z., Khan, A. and Hussain, I. 2010. Pathological effects of aflatoxin and their amelioration by vitamin E in White Leghorn layers. *Pak. Vet. J.* **30(3):** 155-162.

Madrigal-Santillan, E., Alvarez-Gonzalez, I., Marquez-Marquez, R., Velazquez-Guadarrama, N. and Madrigal-Bujaidar, E. 2007. Inhibitory effect of mannan on the toxicity produced in mice fed aflatoxin B1 contaminated corn. Arch. Environ. *Contam. Toxicol.* 53: 466-472.

Marquez, R. N. M. and Hernandez, T. R. 1995. Aflatoxin adsorbent capacity of two Mexican aluminosilicates in experimentally contaminated chick diet. *Food Additives and Contaminants*. 12: 431-433.

Meissonnier, G. M., Laffitte, J., Loiseau, N., Benoit, E., Raymond, I., Pinton, P., Cossalter, A. M., Bertin, G., Oswald, I. P. and Galtier, P. 2007. Selective impairment of drug-metabolizing enzymes in pig liver during subchronic dietary exposure to aflatoxin B1. *Food Chem. Toxicol.* **45:** 2145-2154.

Miller, D. M. and Wilson, D. M. 1994. Veterinary diseases related to aflatoxins. In: Eaton, D. L., Groopman, J. D. (Eds.), The Toxicology of Aflatoxins. Academic Press, Inc., New York, pp. 347-364.

**Oguz, H., Hadimli, H. H., Kurtoglu, V. and Erganis, O. 2003.** Evaluation of humoral immunity of broilers during chronic aflatoxin (50 and 100 ppb) and clinoptilolite exposure. *Revue de Medicine Veterinaire.* **154:** 483-486.

**Oguz, H., Kurtoglu, V. and Coskun, B. 2000.** Preventive efficacy of clinoptilolite in broilers during chronic aflatoxin (50 and 100 ppb) exposure. *Research in Veterinary Science*. **69:** 197-201.

Ortatatli M., Oguz, H., Hatipoglu, F. and Karaman, M. 2005. Evaluation of pathological changes in broilers during chronic aflatoxin (50 and 100 ppb) and clinoptilolite exposure. *Research in Veterinary Science*. **78:** 61-68. Ortatatli, M. and Oguz, H. 2001. Ameliorative effects of dietary clinoptilolite on pathological changes in broiler chickens during aflatoxicosis. *Research in Veterinary Science*. **71**: 59-66.

Ozen, H., Karaman, M., Cigremis, Y., Tuzcu, M., Ozcan, K. and Erdag, D. 2009. Effectiveness of melatonin on aflatoxicosis in chicks. *Res. Vet. Sci.* 86: 485-489.

Quist, C. F., Bounous, D. I., Kilburn, J. V., Nettles, V. F. and Wyatt, R. D. 2000. The effect of dietary aflatoxin on wild turkey poults. *Journal of Wildlife Disease*. 36: 236-444.

Kumar, R. and Chidambaram, B. 2009. Histopathological changes in broiler chickens fed aflatoxin and cyclopiazonic acid. *Veterinarski Arhiv.* **79(1):** 31-40.

Rawal, S., Kim, J. E. and Coulombe Jr. R. 2010. Aflatoxin B1 in poultry toxicology, metabolism and prevention. *Res. Vet. Sci.* 89: 325-331.

Richard, J. L. 2007. Some major mycotoxins and their mycotoxicoses an overview. Int. J. Food Microbiol. **119**: 3-10.

Sawarkar, A. R., Sonkusale, P. M., Kurkure, N. V., Jangade, C. R., Maini S. and Ravikanth K. 2011. Experimental afla & ochratoxin induced mixed mycotoxicosis in broiler and its amelioration with herbomineral toxin binder toxiroak gold. *International Journal of Poultry Science*. **10**(7): 560-566.

Sell, S., Xu, K. L., Huff, W. E., Kubena, L. F., Harvey, R. B., Dunsford and H. A. 1998. Aflatoxin exposure produces serum a fetoprotein elevations and marked oval cell proliferation in young male Pekin ducklings. *Pathology*. **30**: 34-39.

Shah, H. U., Simpson, T. J., Alam, S., Khattak, K. F. and Perveen, S., 2010. Mould incidence and mycotoxin contamination in maize kernels from Swat Valley, North West Frontier Province of Pakistan. *Food Chem. Toxicol.* **48**: 1111-1116.

Shotwell, O. L., Hesseltine, C. V., Stubblefield, R. D. and Sorenson, W. G. 1966. Production of aflatoxin on rice. *Applied Microbiology*. 14: 425-429.

Sirajudeen, M., Gopi, K., Tyagi, J. S., Moudgal, R. P., Mohan, J. and Singh, R. 2011. Protective effects of melatonin in reduction of oxidative damage and immunosuppression induced by aflatoxin B1contaminated diets in young chicks. Environ. *Toxicol.* 26: 153-160.

**Snedecor, G. M. and Cochran, W. C. 1967.** Statistical methods (6<sup>th</sup> Edn.) published by oxford & IBN publishing Co., Kalkatta-16.

Starling, K., Aggarwal, A., Srinivasa Rao, G. and Malik, J. K. 2012. Effects of aflatoxin B1 on tissue residues of enrofloxacin and its metabolite ciprofloxacin in broiler chickens. *Environmental toxicology and pharmacology*. **33**: 121-126.